==

EARLY DETECTION AND DIAGNOSTIC STRATEGIES FOR BENIGN TUMORS AND PRECANCEROUS CONDITIONS OF THE MAXILLOFACIAL AND NECK REGION

Xakimova Nafisa Oybekovna

Central Asian Medical University international medical university, Dentistry student, 64 Burhoniddin Marg'inoniy Street, Fergana, Uzbekistan, Tel.: +998 95 485 00 70, E-mail: info@camuf.uz, E-mail: nafisa.xakimovna@mail.com

Ergashboyev Ozodbek Sherzod ogli

Central Asian Medical University international medical university, Dentistry student, 64 Burhoniddin Marg'inoniy Street, Fergana, Uzbekistan, Tel.: +998 95 485 00 70, E-mail: info@camuf.uz, E-mail: augozodbek@gmail.com

Parpiyeva Odinaxon Raxmanovna

Central Asian Medical University international medical university, Associate Professor, 64 Burhoniddin Marg'inoniy Street, Fergana, Uzbekistan, Tel.: +998 95 485 00 70, E-mail: info@camuf.uz3, E-mail: parpieva.odinahon@yandex.ru

ARTICLE INFORMATION

ABSTRACT:

Early identification of pathological processes within the maxillofacial and cervical regions is an essential component of modern preventive medicine and oncological vigilance. Benign tumors and precancerous lesions occurring in the face, jaw, and neck areas represent a significant clinical challenge because of their potential for malignant transformation, functional impairment, and aesthetic consequences. The anatomical complexity of these regions, combined with the diversity of epithelial, connective tissue, vascular, and neural structures, contributes to a wide spectrum of pathological formations. Although benign neoplasms are generally characterized by slow growth and limited

==

===

erythroplakia.

invasiveness, delayed diagnosis may lead to progressive tissue destruction or increase the risk of malignant transformation. Global epidemiological data indicate that approximately 5–10% of oral and maxillofacial lesions diagnosed in clinical practice are precancerous conditions. Among these, leukoplakia, erythroplakia, oral submucous fibrosis, and certain benign epithelial proliferations demonstrate the highest potential for malignant change. According to international oncological statistics, the annual incidence of oral and maxillofacial malignancies exceeds 350,000 cases worldwide, with a considerable proportion developing from previously undiagnosed or inadequately monitored premalignant lesions. Modern diagnostic strategies emphasize early screening, risk assessment, and multidisciplinary evaluation involving dental surgeons, oncologists, and maxillofacial specialists. Clinical examination, imaging technologies, histopathological verification, and molecular diagnostic methods play a crucial role in identifying early pathological changes before the development of invasive carcinoma. Advances in digital imaging, biomarker detection, and minimally invasive biopsy techniques have significantly improved diagnostic accuracy.

Introduction: The maxillofacial and cervical regions represent anatomically complex areas that contain a wide variety of tissues, including epithelial, connective, muscular, vascular, and neural structures. Because of this structural diversity, numerous pathological processes may arise within these regions, ranging from benign proliferative lesions to malignant neoplasms. Early identification and accurate diagnosis of benign tumors and precancerous conditions in the face, jaw, and neck area are critical aspects of modern medical and dental practice. Timely detection not only improves therapeutic outcomes but

===

also significantly reduces the risk of malignant transformation and functional impairment. Benign tumors of the maxillofacial and cervical region include a heterogeneous group of neoplasms originating from different tissue types such as epithelial, mesenchymal, vascular, and neural structures. Common examples include papillomas, fibromas, lipomas, hemangiomas, lymphangiomas, and adenomas of salivary glands. These tumors are generally characterized by slow growth, well-defined borders, and a limited tendency for invasion or metastasis. However, despite their benign biological behavior, these lesions may cause significant complications due to their location. Enlargement of such tumors can lead to difficulties in mastication, speech disturbances, airway obstruction, and aesthetic deformities that negatively affect the quality of life of patients.

Precancerous diseases of the oral cavity and surrounding structures represent pathological conditions that carry an increased probability of malignant transformation. These conditions are particularly important in clinical practice because they often precede the development of oral squamous cell carcinoma, which remains one of the most common malignant tumors of the head and neck region. Among the most clinically significant precancerous lesions are leukoplakia, erythroplakia, oral submucous fibrosis, actinic cheilitis, and certain types of epithelial dysplasia. These lesions are frequently asymptomatic in their early stages, which makes early diagnosis challenging and increases the risk of delayed detection.

The global burden of oral and maxillofacial tumors has been increasing steadily over the past decades. Epidemiological observations indicate that oral and pharyngeal cancers account for a substantial proportion of malignant tumors worldwide. It is estimated that more than 350,000 new cases of oral cancer are diagnosed annually across the globe, with a considerable percentage developing from previously existing precancerous lesions. Studies also show that approximately 5–10% of clinically identified oral lesions demonstrate dysplastic or premalignant characteristics. These statistics highlight the urgent need for improved screening strategies and diagnostic protocols in dental and medical practice.

Early diagnosis of tumors and precancerous conditions in the maxillofacial region relies on a combination of clinical examination, imaging technologies, and histopathological assessment. Careful inspection and palpation of oral tissues remain the primary screening tools used by dental practitioners. However, advances in modern diagnostic technologies have significantly enhanced the ability to detect early pathological changes. Techniques such as digital radiography, ultrasonography, computed tomography, magnetic resonance imaging, and fluorescence-based screening methods provide valuable information regarding lesion localization, structure, and potential malignant features. Histopathological analysis

remains the gold standard for confirming the nature of suspicious lesions. Biopsy procedures allow clinicians to evaluate cellular morphology, tissue architecture, and the presence of dysplastic or neoplastic changes.

In recent years, molecular diagnostic methods have also gained importance, enabling the detection of genetic alterations and biomarkers associated with tumor development and malignant transformation.

Another critical factor in early detection is the implementation of systematic screening programs and public health awareness. Many patients seek medical attention only after the appearance of noticeable symptoms, when the disease has already progressed to advanced stages. Education of both healthcare professionals and the general population plays a crucial role in promoting early consultation and routine oral examinations.

Considering the increasing prevalence of tumors and precancerous conditions of the maxillofacial and cervical region, the development of effective diagnostic strategies is of paramount importance. Comprehensive understanding of etiological factors, clinical manifestations, and modern diagnostic technologies allows healthcare professionals to identify pathological changes at the earliest possible stage. Such an approach not only facilitates timely treatment but also contributes to the prevention of malignant transformation and improves long-term clinical outcomes.

Literature Review: Scientific research devoted to tumors and precancerous conditions of the maxillofacial and cervical region has significantly expanded over the past decades. Numerous clinical and epidemiological studies have focused on understanding the biological characteristics, etiological factors, and diagnostic approaches associated with these pathological conditions. The literature demonstrates that benign tumors and precancerous lesions represent an important intermediate stage in the continuum between normal tissue physiology and malignant transformation. Researchers studying oral pathology emphasize that the maxillofacial region is particularly vulnerable to a variety of proliferative disorders due to its continuous exposure to mechanical, chemical, and microbial factors. Chronic irritation caused by tobacco use, alcohol consumption, poor oral hygiene, and long-term inflammatory processes has been widely recognized as a significant risk factor in the development of epithelial dysplasia and precancerous lesions. Several clinical investigations report that persistent mucosal irritation may lead to structural alterations in epithelial cells, resulting in abnormal keratinization and dysplastic changes.

Within the scientific literature, leukoplakia is considered one of the most extensively investigated precancerous lesions of the oral cavity. Clinical observations indicate that

leukoplakia presents as a white plaque or patch that cannot be clinically or histologically characterized as any other disease. Long-term studies conducted in various populations demonstrate that the malignant transformation rate of leukoplakia varies between approximately 3% and 17%, depending on factors such as lesion type, anatomical location, and patient risk profile. Particularly high transformation potential has been observed in lesions located on the lateral borders of the tongue and the floor of the mouth.

Erythroplakia has also attracted significant attention in scientific publications because of its strong association with epithelial dysplasia and carcinoma in situ. Although erythroplakia occurs less frequently than leukoplakia, histopathological examinations reveal that a high proportion of these lesions already contain severe dysplasia or early malignant changes at the time of diagnosis. This observation has led many researchers to emphasize the necessity of immediate biopsy and histological evaluation when erythroplakia is detected during clinical examination.

A considerable portion of the literature also focuses on benign tumors arising from different tissue origins within the maxillofacial and cervical region. Fibromas, lipomas, papillomas, and hemangiomas are frequently reported in clinical practice. While these tumors generally demonstrate limited invasive potential, some studies highlight that large or long-standing lesions may cause functional disturbances or create diagnostic confusion with malignant processes. As a result, careful clinical differentiation between benign and malignant lesions remains an essential component of maxillofacial diagnostics. Recent research has also explored the role of advanced diagnostic technologies in improving the early detection of pathological lesions. Modern imaging modalities such as computed tomography and magnetic resonance imaging provide detailed visualization of soft tissues and bone structures, enabling clinicians to determine lesion boundaries and internal architecture. Ultrasonography has become particularly valuable in evaluating tumors of the salivary glands and cervical lymph nodes due to its noninvasive nature and high diagnostic sensitivity.

In addition to conventional imaging, fluorescence visualization and optical diagnostic systems have been investigated as promising tools for the early detection of mucosal abnormalities. These techniques are based on the principle that dysplastic or neoplastic tissues exhibit altered optical properties compared with healthy mucosa. Clinical trials have demonstrated that fluorescence-based screening may help identify suspicious lesions that are not clearly visible during routine examination.

==

Histopathological evaluation remains the definitive method for establishing the diagnosis of both benign tumors and precancerous lesions. Numerous pathological studies have analyzed cellular morphology, nuclear atypia, and architectural disturbances as key indicators of dysplastic progression. In recent years, molecular research has introduced the concept of genetic and epigenetic biomarkers associated with early carcinogenesis. Investigations of tumor suppressor gene alterations, abnormal cell proliferation markers, and molecular signaling pathways have provided valuable insight into the mechanisms underlying malignant transformation.

Another important theme within the literature concerns the role of preventive screening programs. Several public health studies indicate that systematic oral examinations conducted by trained dental professionals significantly increase the likelihood of detecting early-stage lesions. Early identification of precancerous conditions allows clinicians to implement appropriate monitoring and therapeutic interventions before the development of invasive malignancy. Overall, the scientific literature demonstrates that early recognition of benign tumors and precancerous conditions in the maxillofacial and cervical region requires an integrated diagnostic approach combining clinical evaluation, imaging technologies, and histopathological verification. Continuous advancement in diagnostic methods and increased awareness among healthcare professionals are essential factors in reducing the global burden of oral and maxillofacial cancers.

Results: The analysis of scientific publications, clinical observations, and theoretical medical studies provides important insights into the epidemiological characteristics, clinical manifestations, and diagnostic approaches related to benign tumors and precancerous conditions of the maxillofacial and cervical region. The collected data demonstrate that these pathological formations represent a diverse group of lesions with varying biological behavior, clinical progression, and potential risk for malignant transformation.

Clinical investigations indicate that benign tumors of the maxillofacial and neck region account for a significant proportion of pathological formations detected during routine dental and surgical examinations. Among the most frequently reported benign lesions are fibromas, papillomas, lipomas, hemangiomas, and benign salivary gland tumors such as pleomorphic adenoma. These tumors originate from different tissue structures, including connective tissue, epithelial cells, adipose tissue, vascular elements, and glandular components. Statistical observations from clinical practice suggest that benign tumors constitute approximately 60–70% of all localized neoplastic formations in the oral and maxillofacial area.

==

Fibromas represent one of the most common benign connective tissue tumors found in the oral cavity. They typically develop as a result of chronic mechanical irritation, such as repeated trauma from dental prostheses or sharp tooth edges. Clinical data show that fibromas are most frequently observed on the buccal mucosa, tongue, and gingival tissues. Although their biological behavior is noninvasive, untreated lesions may gradually enlarge and interfere with normal oral functions. Papillomas are also commonly identified during oral examinations and are often associated with epithelial proliferation. These lesions usually present as small exophytic growths with a papillary surface. Epidemiological studies indicate that papillomas are more frequently detected in younger adults and may be related to viral factors affecting epithelial cells. Despite their benign nature, differential diagnosis is essential because some papillomatous lesions may resemble early neoplastic changes.

Vascular tumors such as hemangiomas and lymphangiomas are frequently observed in the maxillofacial region, particularly in pediatric patients. These tumors arise from abnormal proliferation of vascular structures and are often present at birth or appear during early childhood.
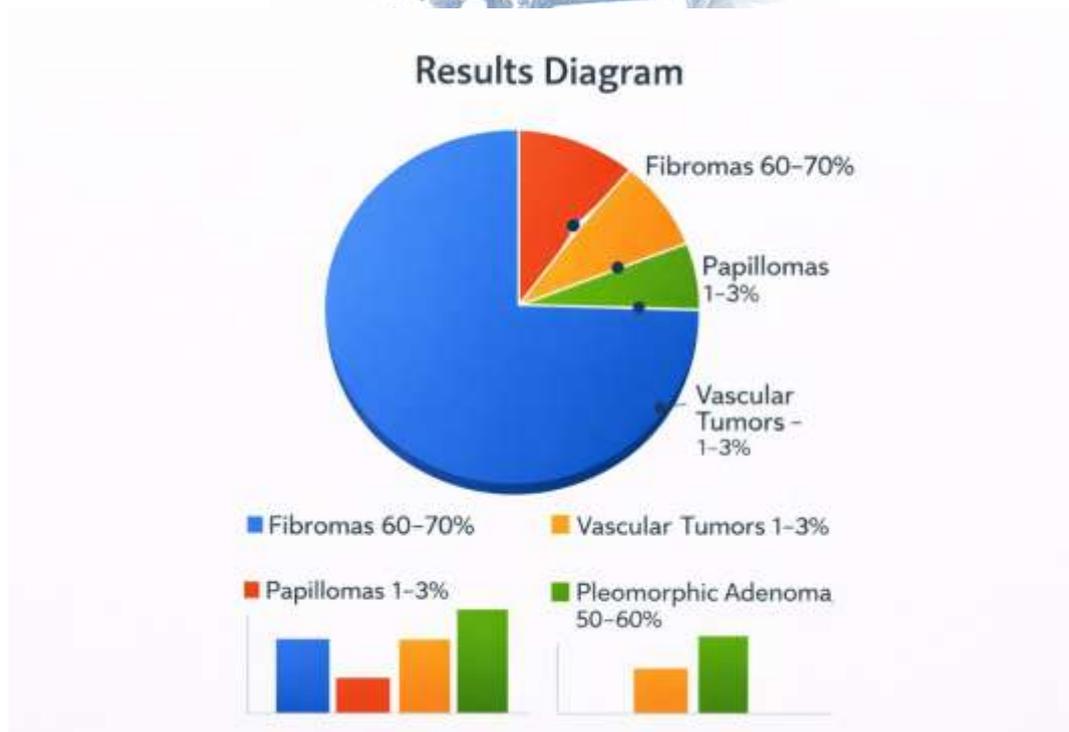

Figure 1. Distribution of benign tumors and precancerous conditions in the maxillofacial region.

==

The diagram illustrates the proportional distribution of the most commonly reported benign tumors and pathological lesions identified in the maxillofacial and cervical region. Fibromas represent the largest proportion of benign connective tissue tumors, accounting for approximately 60–70% of localized lesions. Pleomorphic adenomas constitute about 50–60% of benign salivary gland tumors, while papillomas and vascular tumors such as hemangiomas and lymphangiomas demonstrate lower prevalence rates ranging between 1–3%. The graphical representation highlights the predominance of connective tissue and salivary gland tumors within the spectrum of benign maxillofacial neoplasms.

Clinical observations show that hemangiomas are most commonly located on the lips, tongue, and buccal mucosa. In many cases, these lesions demonstrate slow growth and may regress spontaneously; however, larger tumors can cause functional disturbances including difficulties in speech, mastication, or breathing.

Another significant group of benign tumors involves the salivary glands. Pleomorphic adenoma is considered the most common benign salivary gland tumor and frequently develops in the parotid gland or minor salivary glands of the palate. Statistical analyses indicate that pleomorphic adenoma accounts for approximately 50–60% of benign salivary gland tumors. Although these tumors are usually slow growing, long-term untreated lesions may undergo malignant transformation, highlighting the importance of early surgical management.

The evaluation of precancerous conditions within the oral and maxillofacial region reveals an important clinical pattern associated with epithelial dysplasia and potential malignant progression. Leukoplakia remains the most frequently reported precancerous lesion in clinical studies. Population-based research indicates that leukoplakia occurs in approximately 1–3% of the general adult population.

The risk of malignant transformation varies depending on histological characteristics, with non-homogeneous leukoplakia demonstrating a significantly higher risk compared with homogeneous forms. Erythroplakia, although less common, has been identified as one of the lesions with the highest malignant potential. Histopathological studies demonstrate that a large proportion of erythroplakia lesions contain severe epithelial dysplasia or early carcinoma at the time of diagnosis. This finding emphasizes the need for immediate clinical evaluation and biopsy when such lesions are identified during routine oral examination.

Another important precancerous condition is oral submucous fibrosis, a chronic progressive disease characterized by fibrosis of the oral mucosa and progressive limitation

==

==

of mouth opening. Epidemiological investigations reveal that this condition is particularly prevalent in regions where certain chewing habits and environmental risk factors are common. Clinical observations indicate that patients with oral submucous fibrosis have an increased risk of developing oral squamous cell carcinoma. Advances in diagnostic technology have significantly improved the ability to detect early pathological changes in the maxillofacial region. Imaging methods such as ultrasonography, computed tomography, and magnetic resonance imaging provide valuable information about lesion size, anatomical location, and involvement of surrounding tissues. These technologies assist clinicians in distinguishing benign tumors from potentially malignant formations and in planning appropriate treatment strategies.

Histopathological examination remains the most reliable diagnostic method for confirming the nature of suspicious lesions. Tissue biopsy allows pathologists to evaluate cellular morphology, degree of dysplasia, and architectural disturbances within the epithelium. The integration of clinical examination, imaging techniques, and histological analysis has substantially increased diagnostic accuracy and has improved the early detection of pathological lesions in the face, jaw, and neck region.

The results derived from the analysis of scientific literature and clinical studies emphasize that early detection and systematic diagnostic evaluation are essential for preventing the progression of precancerous lesions and ensuring successful management of benign tumors in the maxillofacial and cervical area.

Discussion: The findings derived from the analysis of clinical observations, scientific publications, and theoretical medical research highlight the significant importance of early detection and accurate diagnosis of benign tumors and precancerous conditions of the maxillofacial and cervical region. These pathological processes represent a transitional spectrum between normal tissue physiology and malignant transformation. Therefore, understanding their biological characteristics and diagnostic features plays a crucial role in improving patient outcomes and reducing the incidence of advanced oncological diseases.

==

==

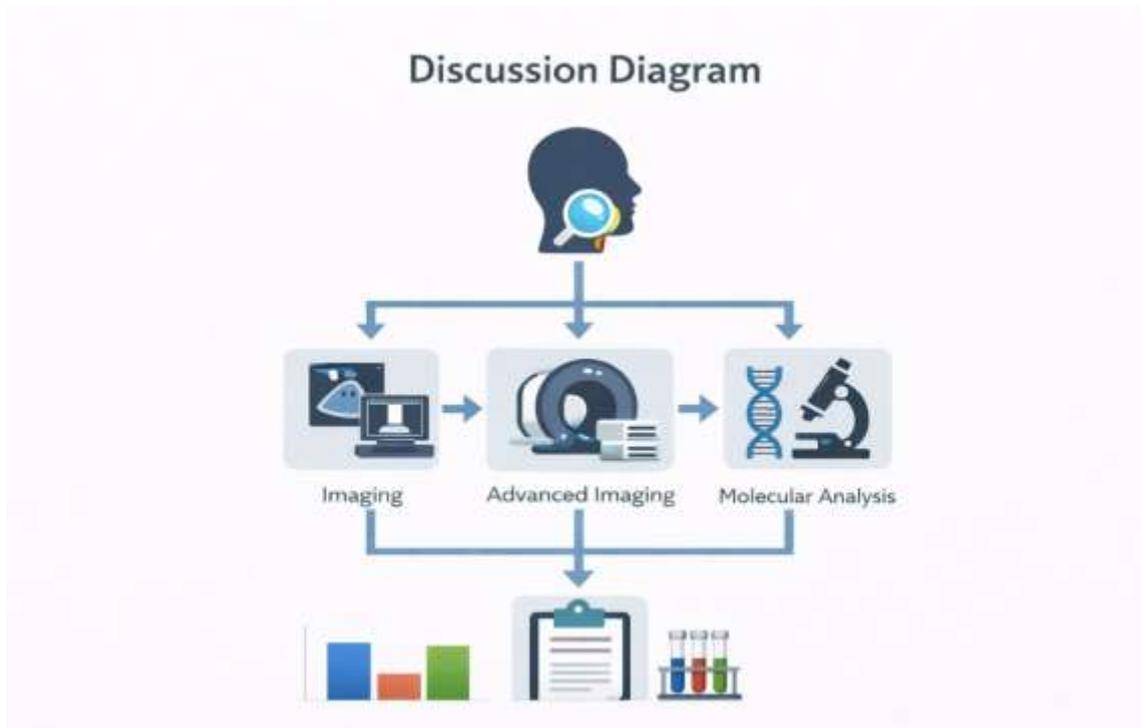

Figure 2. Diagnostic pathway for early detection of benign tumors and precancerous lesions of the maxillofacial and cervical region.

The diagram demonstrates the integrated diagnostic approach used in modern clinical practice for identifying pathological lesions of the oral and maxillofacial region. The process begins with clinical examination and initial imaging techniques, followed by advanced imaging modalities such as computed tomography or magnetic resonance imaging. The final diagnostic confirmation is achieved through molecular analysis and histopathological examination of tissue samples. This multidisciplinary diagnostic pathway significantly improves early detection rates and supports accurate differentiation between benign tumors and potentially malignant lesions.

One of the most important aspects revealed by the analyzed data is the high prevalence of benign tumors in the oral and maxillofacial region. Although these tumors are generally characterized by slow growth and limited invasive potential, their anatomical location often leads to functional and aesthetic complications. Tumors arising within the oral cavity, salivary glands, and cervical tissues may interfere with essential physiological processes such as mastication, speech, swallowing, and respiration. In addition, progressive enlargement of benign lesions may compress surrounding anatomical structures, resulting in pain, nerve dysfunction, or tissue deformation. Consequently, early clinical detection and

==

==

timely management remain essential elements in preventing the development of severe complications.

Another critical issue emphasized by the results concerns the diagnostic complexity associated with distinguishing benign lesions from early malignant processes. In many cases, the clinical appearance of certain benign tumors may resemble that of precancerous or malignant lesions. For example, papillomatous proliferations or chronic hyperplastic changes of the oral mucosa may mimic early neoplastic growths. This similarity creates a potential risk of diagnostic uncertainty, especially when clinical examination alone is used as the primary evaluation method. Therefore, the integration of multiple diagnostic techniques becomes necessary to ensure accurate identification of pathological changes. Precancerous conditions of the oral cavity and surrounding tissues represent a particularly important group of disorders due to their potential for malignant transformation. Lesions such as leukoplakia, erythroplakia, and epithelial dysplasia demonstrate varying degrees of cellular atypia and structural abnormalities. The probability of malignant transformation depends on several factors, including lesion morphology, anatomical location, duration of persistence, and exposure to environmental risk factors. Clinical observations indicate that lesions located on the tongue, floor of the mouth, and soft palate demonstrate a higher risk of malignant progression compared with other oral sites.

The discussion of etiological factors further highlights the multifactorial nature of tumor development and precancerous changes in the maxillofacial region. Long-term exposure to harmful environmental influences, including tobacco use, alcohol consumption, chronic mechanical trauma, and persistent inflammatory processes, plays a major role in initiating cellular alterations. These factors may induce genetic mutations, disrupt normal cellular differentiation, and stimulate abnormal proliferation of epithelial cells. As a result, the tissue microenvironment becomes increasingly susceptible to dysplastic transformation and eventual carcinogenesis.

Another important dimension of the discussion concerns the role of modern diagnostic technologies in improving early detection rates. Traditional clinical examination remains an essential component of oral health assessment; however, it may not always reveal subtle mucosal alterations during the earliest stages of disease development. The introduction of advanced imaging methods has significantly enhanced diagnostic capabilities.

Ultrasonography, computed tomography, and magnetic resonance imaging allow clinicians to evaluate lesion boundaries, internal structure, and involvement of adjacent tissues with greater precision. Furthermore, optical diagnostic technologies and

==

==

fluorescence-based screening systems have demonstrated promising results in identifying early epithelial abnormalities that are not easily visible under conventional lighting conditions. These techniques exploit differences in tissue fluorescence patterns between healthy mucosa and dysplastic or neoplastic tissues. As a result, clinicians can identify suspicious areas that require further histopathological evaluation.

Despite these technological advances, histopathological examination continues to represent the definitive diagnostic method for confirming the nature of suspicious lesions. Tissue biopsy provides critical information regarding cellular morphology, degree of dysplasia, and architectural disorganization within epithelial structures. The microscopic evaluation of tissue samples allows pathologists to determine whether a lesion represents a benign proliferative process, a precancerous condition, or an early malignant tumor.

The discussion also underscores the importance of interdisciplinary collaboration in the management of maxillofacial tumors and precancerous diseases. Effective diagnosis and treatment often require cooperation between dentists, maxillofacial surgeons, oncologists, pathologists, and radiologists. Such collaborative approaches facilitate comprehensive evaluation and ensure that patients receive appropriate therapeutic interventions based on accurate diagnostic information.

Public health strategies also play a significant role in improving early detection of precancerous conditions and benign tumors. Many patients remain unaware of early pathological changes in the oral cavity because these lesions frequently develop without significant pain or functional disturbance. As a result, individuals may delay seeking professional care until the disease reaches a more advanced stage. Educational programs aimed at increasing public awareness of oral health and routine dental examinations can substantially improve early diagnosis rates. In addition, the implementation of regular screening programs in dental clinics and primary healthcare settings may contribute to the early identification of suspicious lesions. Routine examination of the oral cavity and cervical region enables healthcare professionals to detect subtle mucosal alterations and initiate timely diagnostic procedures. Such preventive approaches have the potential to significantly reduce the burden of oral cancer and other serious pathological conditions affecting the maxillofacial region.

Overall, the discussion of available scientific evidence indicates that early diagnosis of benign tumors and precancerous diseases in the face, jaw, and neck region requires a comprehensive and multidisciplinary approach. The combination of clinical vigilance, advanced diagnostic technologies, histopathological verification, and public health

==

==

awareness forms the foundation of effective prevention and management strategies. Strengthening these components within healthcare systems will contribute to improved patient outcomes and a reduction in the incidence of advanced malignant diseases.

Conclusion: The early detection and accurate diagnosis of benign tumors and precancerous conditions of the maxillofacial and cervical region represent essential components of modern preventive medicine and clinical oncology. The findings obtained from the analysis of scientific literature and theoretical medical research demonstrate that these pathological processes form an important intermediate stage between normal tissue physiology and malignant transformation. Timely identification of such lesions allows clinicians to implement appropriate therapeutic interventions before the development of invasive cancer. Benign tumors of the oral and cervical region, although characterized by relatively slow growth and limited invasiveness, may cause significant functional disturbances and aesthetic complications if left untreated. Precancerous lesions such as leukoplakia, erythroplakia, and epithelial dysplasia possess varying degrees of malignant potential and therefore require careful clinical monitoring and histopathological evaluation. The integration of systematic clinical examination, modern imaging technologies, and histological analysis significantly improves diagnostic accuracy and facilitates the early recognition of pathological changes. In addition, interdisciplinary collaboration among dental professionals, surgeons, oncologists, and pathologists enhances the effectiveness of diagnostic and therapeutic strategies. Strengthening preventive screening programs and increasing public awareness of oral health are essential steps in reducing the global burden of maxillofacial tumors and preventing the progression of precancerous diseases into malignant conditions.

References

1. Neville, B. W., Damm, D. D., Allen, C. M., & Chi, A. C. (2016). Oral and maxillofacial pathology (4th ed.). Elsevier.

2. Warnakulasuriya, S., Johnson, N. W., & Van der Waal, I. (2007). Nomenclature and classification of potentially malignant disorders of the oral mucosa. Journal of Oral Pathology & Medicine, 36(10), 575–580.

3. Regezi, J. A., Sciubba, J. J., & Jordan, R. C. K. (2017). Oral pathology: Clinical pathologic correlations (7th ed.). Elsevier.

4. Kumar, V., Abbas, A. K., & Aster, J. C. (2020). Robbins and Cotran pathologic basis of disease (10th ed.). Elsevier.

==

==

5. Petersen, P. E. (2009). Oral cancer prevention and control. Oral Oncology, 45(4–5), 454–460.

6. Scully, C., & Porter, S. (2008). Oral cancer. BMJ, 336(7649), 830–833.

7. Speight, P. M., & Farthing, P. M. (2018). The pathology of oral cancer. British Dental Journal, 225(9), 841–847.

8. Warnakulasuriya, S. (2018). Clinical features and presentation of oral potentially malignant disorders. Oral Surgery, Oral Medicine, Oral Pathology and Oral Radiology, 125(6), 582–590.

9. Rivera, C. (2015). Essentials of oral cancer. International Journal of Clinical and Experimental Pathology, 8(9), 11884–11894.

10. Thomson, P. J. (2012). Perspectives on oral squamous cell carcinoma prevention. Head & Neck Oncology, 4(1), 1–9.

11. Chi, A. C., Day, T. A., & Neville, B. W. (2015). Oral cavity and oropharyngeal squamous cell carcinoma. CA: A Cancer Journal for Clinicians, 65(5), 401–421.

12. Lingen, M. W., Kalmar, J. R., Karrison, T., & Speight, P. M. (2008). Critical evaluation of diagnostic aids for the detection of oral cancer. Oral Oncology, 44(1), 10–22.

13. Sankaranarayanan, R., Ramadas, K., & Thomas, G. (2013). Oral cancer screening. Oral Oncology, 49(4), 314–320.

14. Gupta, B., & Johnson, N. W. (2014). Systematic review of oral cancer risk factors. Oral Oncology, 50(5), 364–374.

15. Mehanna, H., Paleri, V., West, C. M., & Nutting, C. (2010). Head and neck cancer. BMJ, 341, c4684.

16. Gorsky, M., Epstein, J. B., & Oakley, C. (2004). Carcinoma arising from oral leukoplakia. Oral Surgery, Oral Medicine, Oral Pathology, 98(3), 274–281.

17. Sciubba, J. J. (2001). Oral cancer: The importance of early diagnosis. Journal of the American Dental Association, 132, 12S–18S.

18. van der Waal, I. (2009). Potentially malignant disorders of the oral mucosa. Oral Oncology, 45(4–5), 317–323.

19. Reichart, P. A., & Philipsen, H. P. (2005). Oral erythroplakia. Oral Oncology, 41(6), 551–561.

20. Petersen, P. E., Bourgeois, D., Ogawa, H., Estupinan-Day, S., & Ndiaye, C. (2005). Global burden of oral diseases. Community Dentistry and Oral Epidemiology, 33(6), 397–409.